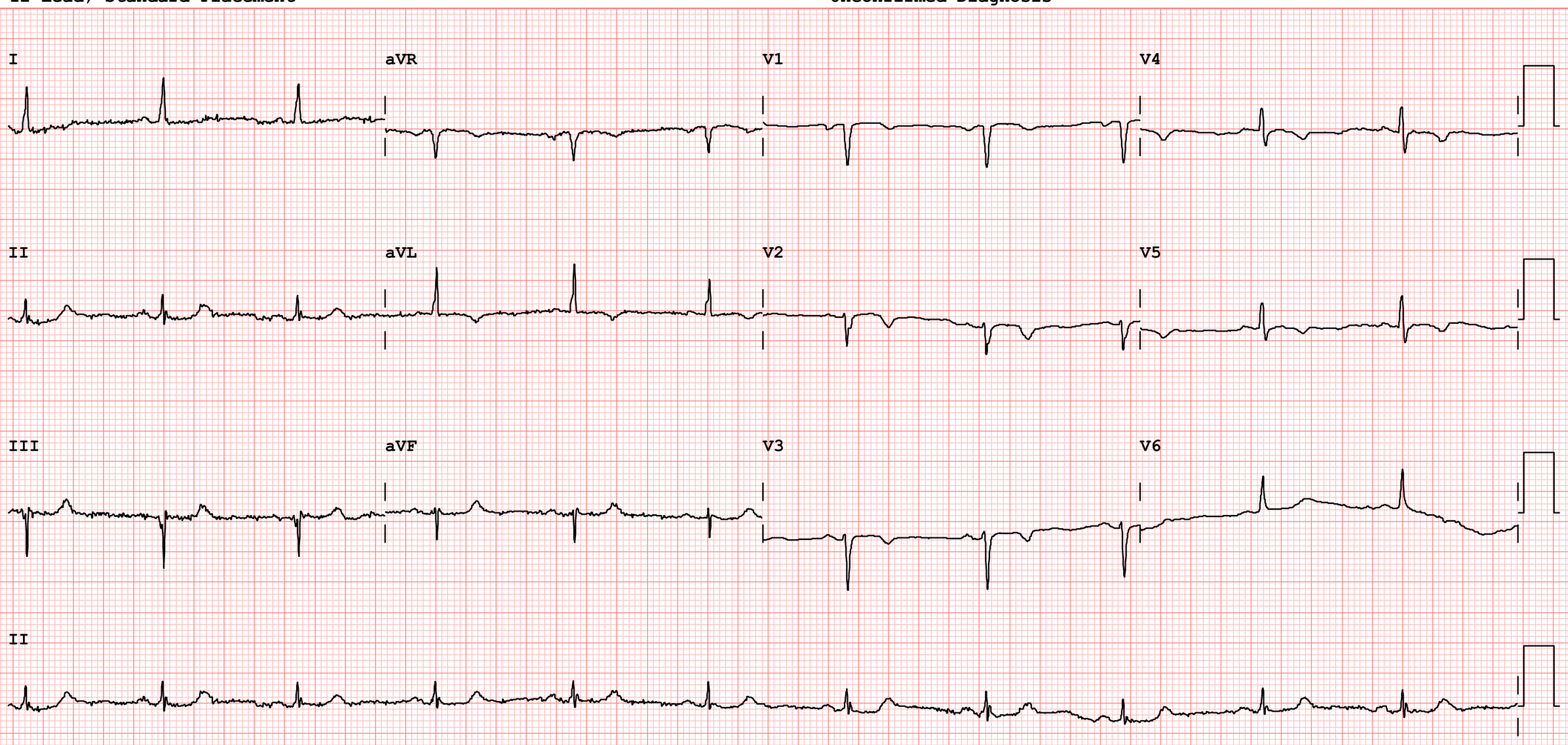
THEEGALA VENKATESHWARRAO 22/06/2022 10:30:59

75 Years Male SRINIVASA HEART CENTRE,HNK,WGL.

Rate	66	. SINUS RHYTHM	normal P axis, V-rate 50- 99
RR	909	. VENTRICULAR PREMATURE COMPLEX	V complex w/ short R-R interval
PR	140	. INFERIOR INFARCT, OLD	Q >35mS, II III aVF
QRSD	114	. PROBABLE ANTERIOR INFARCT, AGE INDETERMINATE	Q >35mS, T neg, V2-V5
QT	387	. BASELINE WANDER IN LEAD(S) V2,V3,V5,V6	
QTcB	406		
QTcF	400		
--AXIS--			
P	31		
QRS	-2		
T	94		

- ABNORMAL ECG -

12 Lead; Standard Placement Unconfirmed Diagnosis



Device: Speed: 25 mm/sec Limb: 10 mm/mV Chest: 10.0 mm/mV F 60~ 0.15-150 Hz 100B CL P?